CLINICAL IMAGE

Surgical Repair of Coarctation of Aorta

Mohd Akbar Bhat

Department of CVTS, SKIMS, Srinagar.

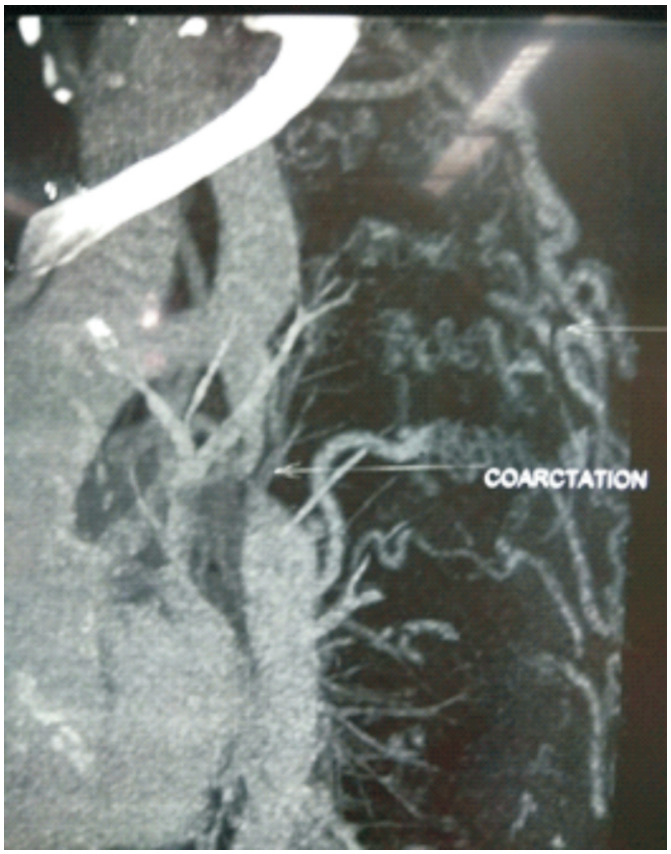


Fig. 1.CT Angiogram of a patient with Coarctation of Aorta

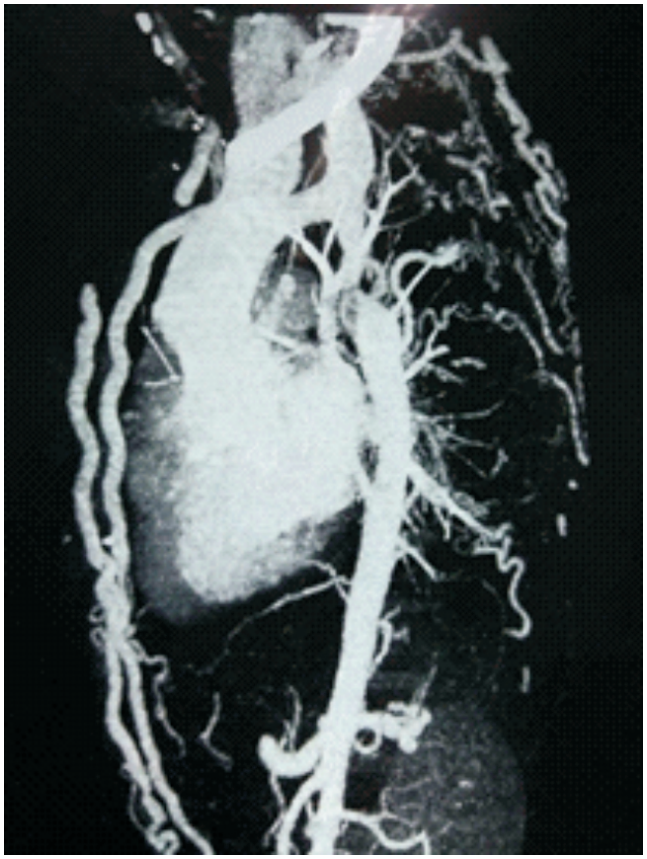


Fig. 2. Photograph of coarctation area before repair

Correspondence:
Mohd Akbar Bhat
Department of CVTS, SKIMS, Srinagar.
Email: drmakbarbhat@yahoo.co.uk
Cell no. 9419084888

Access this article online

Website: www.jmsskims.org

DOI: https://doi.org/10.33883/jms.v24i1.837

How to cite this article: Bhat MA. Surgical Repair of Coarctation of Aorta. JMS 2021;24(1):41-42

Received: 2021-03-27 Accepted: 2021-03-29

This is an open-access article distributed under the terms of the Creative Commons Attribution License (CC BY 4.0), which permits unrestricted use, distribution, and reproduction in any medium, provided the original author and source are credited.

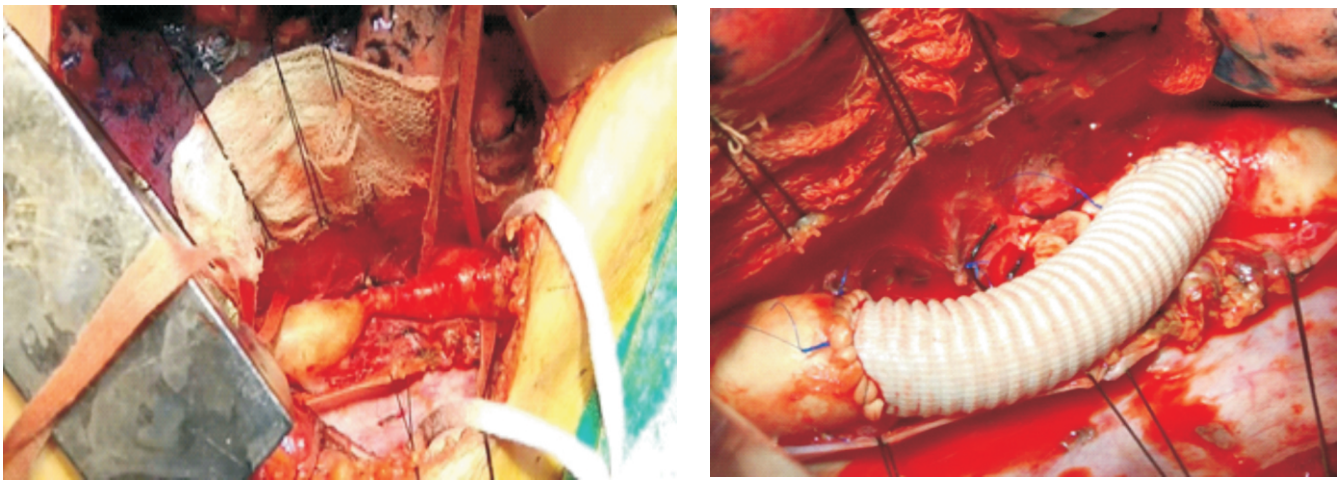


Fig. 3. Operative photograph after repair (interposition dacron graft)